



Reason Claudication
Outcome Not viewed, Patent

Right

180

1.00

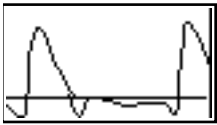

Good

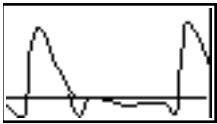

Good

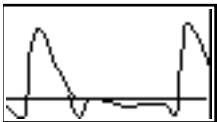

Good

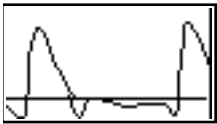

Good

Brachial

Common Femoral

Good

High Thigh

Low Thigh

Popliteal

Good

High Calf

Peroneal

Anterior Tibial

Good

Posterior Tibial

Good

Dorsalis Pedis

Toe Pressure

Post Exercise

Left

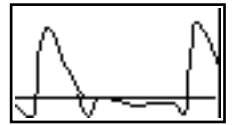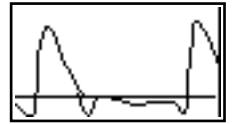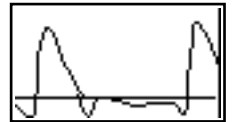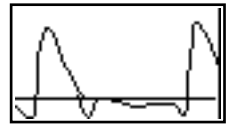

Notes

BILATERAL LOWER LIMB ARTERIAL DUPLEX ASSESSMENT

Abdominal aorta -patent with good biphasic waveforms and PSV 88cm/s. The abdominal aorta appears normal calibre (maximum AP = 1.7cm), with no evidence of focal dilatation or aneurysm identified.

RIGHT:

Good biphasic waveforms noted in the common iliac, external iliac, common femoral, profunda, superficial femoral, popliteal, anterior tibial and posterior tibial arteries with PSV 78, 93, 118, 52, 100, 70, 51 and

Assessed by Ranit Shail, MCVS

Printed on 25/07/2024 at 2:03 pm

Checked by

Please note, this is a technical report to be interpreted by a medical professional. If you are a patient reading the report and require further help, please discuss the report with the person who referred you for the examination.

83cm/s.

TPT is patent; origins of 2 vessel run-off noted.

LEFT:

Good biphasic waveforms noted in the common iliac, external iliac, common femoral, profunda, superficial femoral, popliteal, anterior tibial and posterior tibial arteries with PSV 108, 72, 129, 64, 101, 63, 75 and 83cm/s.

TPT is patent; origins of 2 vessel run-off noted.

Unable to perform ABPIs due to patient discomfort upon cuff inflation around the calf.

CONCLUSION: No evidence of significant arterial disease identified in the right and left lower limbs from this assessment.

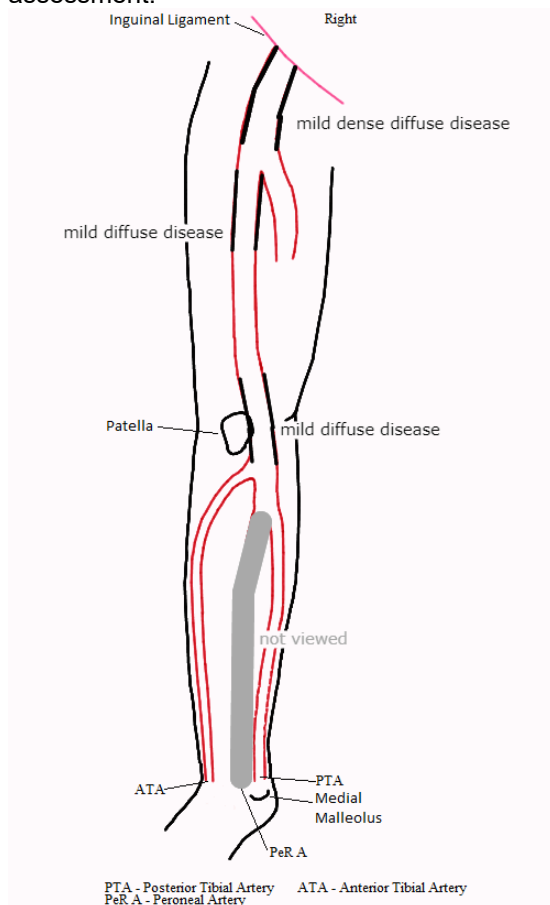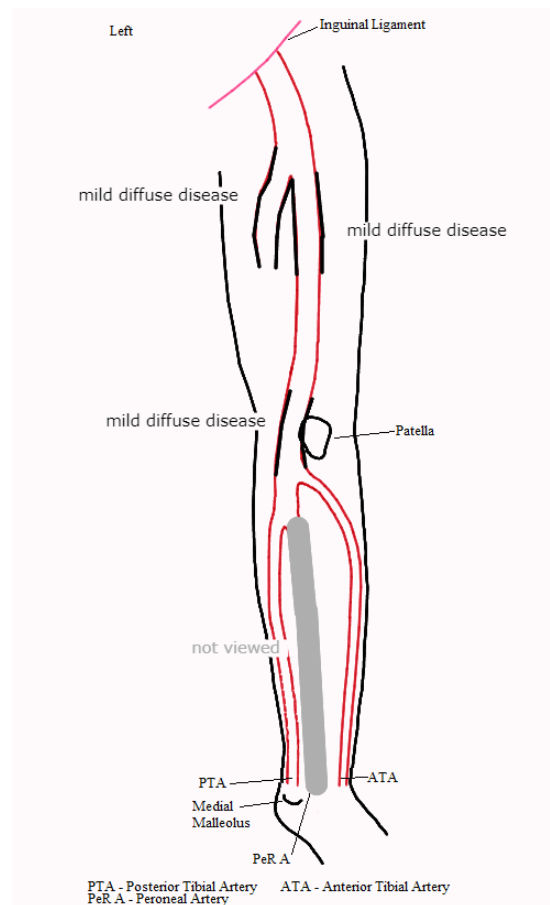

Assessed by **Ranit Shail, MCVS**

Printed on 25/07/2024 at 2:03 pm

Checked by _____

Please note, this is a technical report to be interpreted by a medical professional. If you are a patient reading the report and require further help, please discuss the report with the person who referred you for the examination.